



# Solitary Median Maxillary Central Incisor Syndrome: An Exploration of the Pathogenic Mechanism

### Jie Li, Dandan Liu, Yang Liu, Chenying Zhang\* and Shuguo Zheng\*

Department of Preventive Dentistry, Peking University School and Hospital of Stomatology and National Center of Stomatology and National Clinical Research Center for Oral Diseases and National Engineering Research Center of Oral Biomaterials and Digital Medical Devices, Beijing, China

This study aimed to identify the genetic cause of one Chinese family with solitary median maxillary central incisor (SMMCI) and explore the relationship between genotype and its phenotype. One Chinese family with clinical diagnosis of SMMCI was collected. Single Nucleotide Polymorphism (SNP) array was performed and identified variation was confirmed by whole-genome sequencing (WGS). The reported chromosomal abnormalities and pathogenic genes in patients with SMMCI in literature were reviewed and summarized. The proband was an 8-year-old boy presenting a typical solitary median maxillary central incisor with a range of other phenotypic anomalies, including ptosis. SNP array revealed a 14.3 Mbp heterozygous deletion at chromosome 18p11.32-p11.21 in the proband but not in the unaffected parents. WGS further confirmed the identified deletion. 194 genes were involved in the chromosome region. Among them, 12 genes had been shown to be associated with diseases, including *TGIF1*, a reported SMMCI gene. The *de novo* 18p deletion resulted in SMMCI in the present study. Our results provide new genetic evidence that structural abnormality in chromosome 18p contributes to solitary median maxillary central incisor.

Keywords: solitary median maxillary central incisor syndrome, SMMCI, 18p deletion, SNP array, whole-genome sequencing

# INTRODUCTION

Solitary median maxillary central incisor (SMMCI; MIM 147250) syndrome is a complex disorder consisting of multiple, developmental defects involving midline structures of the head, which includes the cranial bones, the maxilla, and related dentition (specifically the central incisor tooth germ), together with other midline structures of the body (Hall, 2006). It is an autosomal dominant genetic disease. The estimated incidence of SMMCI syndrome is 1:50,000 live births (Poelmans et al., 2015). Although it can be an isolated trait, the presence of a SMMCI can be part of a syndrome and predicts associated anomalies, particularly the holoprosencephaly (HPE) spectrum (Nanni et al., 2001), the inheritance pattern of which is also autosomal dominant.

Abnormalities in other midline structures of the body are common in SMMCI syndrome besides the SMMCI tooth. Congenital nasal malformation, including choanal atresia, midnasal stenosis, or congenital pyriform aperture stenosis, is frequently reported in SMMCI cases. Other Common congenital anomalies associated with SMMCI are the following: severe to mild intellectual disability,

**OPEN ACCESS** 

### Edited by:

Mohammad Khursheed Alam, Al Jouf University, Saudi Arabia

### Reviewed by:

Enrique Medina-Acosta, State University of the North Fluminense Darcy Ribeiro, Brazil Tonia Carter, Marshfield Clinic, United States

### \*Correspondence:

Chenying Zhang zhangchy168@163.com Shuguo Zheng kqzsg86@bjmu.edu.cn

#### Specialty section:

This article was submitted to Genetics of Common and Rare Diseases, a section of the journal Frontiers in Genetics

Received: 22 September 2021 Accepted: 03 January 2022 Published: 24 January 2022

### Citation:

Li J, Liu D, Liu Y, Zhang C and Zheng S (2022) Solitary Median Maxillary Central Incisor Syndrome: An Exploration of the Pathogenic Mechanism. Front. Genet. 13:780930. doi: 10.3389/fgene.2022.780930

1

congenital heart disease, and cleft lip and/or palate. In addition, short stature is present in half of the patients (Nanni et al., 2001; Hall, 2006).

SMMCI has been described mainly as part of the spectrum of HPE, in which the brain does not separate into distinct hemispheres and is associated with neurologic impairment and dysmorphism of the brain and face (Fallet-Bianco, 2018; Monteagudo, 2020). The most severe cases of HPE are not compatible with life and often appear as spontaneous abortions, while the less severe cases can be characterized by a SMMCI. Although they are generally mildly affected, patients with SMMCI belong to the HPE spectrum and are at risk to have children with more severe forms of HPE (Marini et al., 2003; El-Jaick et al., 2007). SMMCI has also been sporadically described in other non-HPE conditions, some well recognized, such as CHARGE syndrome, VACTERL syndrome, velocardiofacial (VCF) syndrome, ectodermal dysplasia, and DiGeorge syndrome (Hall, 2006).

Here, our group reported a sporadic SMMCI case. A 14.3 Mbp heterozygous deletion at chromosome 18p11.32-p11.21 was identified by Single Nucleotide Polymorphism (SNP) array in the proband. Whole-genome sequencing (WGS) further confirmed the identified deletion and found 12 genes that had been shown to be associated with diseases in the chromosome region, including *TGIF1*, a reported SMMCI gene.

# MATERIALS AND METHODS

# **Participants**

This study was ethically approved by the Ethical Committee of Peking University School and Hospital of Stomatology (issue number: PKUSSIRB-201840184) and was conducted following the World Medical Association's Declaration of Helsinki. All participants or their guardians signed written informed consent.

The proband was a boy with the age of 8 years old, who was referred to Peking university school and hospital of stomatology with the main complaint of only one maxillary central incisor eruption. Detailed dental treatment history and past medical history were recorded. Clinical and radiographic examinations were performed, and he was diagnosed as SMMCI according to the criteria of clinical diagnosis of SMMCI (Hall, 2006). Detailed clinical examinations were also performed for the proband's family members.

# **Mutation Analysis**

Peripheral blood samples were collected from the participants and genomic DNA was extracted using TIANamp Blood DNA mini kit (Tiangen, Beijing, China) following the manufacturer's instruction. The exons and exon-intron boundaries of the *SHH* gene were amplified by polymerase chain reaction (PCR) using the intron-exon specific primers as described previously (El-Jaick et al., 2007). In brief, the PCR reactions were carried out in a DNA Engine PTC-200 (Bio-Rad Laboratories, Hercules, CA, United States) using the program described elsewhere (Zhang et al., 2017). The amplification products were assessed by 1.2% agarose gel electrophoresis. Purified PCR products were bi-directionally sequenced using an ABI 3730 XL automatic sequencer (Applied Biosystems, Foster City, CA). DNA sequences were analysed using the databases of NCBI and the BLASTN program (BLASTN, RRID:SCR\_001598).

# **SNP Array Analysis**

SNP array was performed to detect the genomic variation on the Infinium Global Screening Array (Illumina, San Diego, CA, United States) following the manufacturer's protocol. The SNP array experiments were performed by FindRare Medical Technology Co., LTD. (Beijing, China). In brief, genomic DNA was hybridized to the array, which includes 700,000 markers genome-wide tagging SNPs and markers targeting all regions of known cytogenetic importance. The array was scanned with the Illumina iScan system (Illumina iScan System, RRID: SCR\_020128) (Illumina, San Diego, CA, United States). Molecular karyotype analysis was performed by GenomeStudio software (GenomeStudio, RRID:SCR 010973) V2011.1 (Illumina, San Diego, CA, United States). Raw data were uploaded in KarvoStudio software (Illumina, San Diego, CA, United States) and B allele frequency and log R ratio were calculated by normalization to a reference "cluster," which was generated from a set of 150-300 clinical samples. B allele frequency = number of B alleles/(number of A+ B alleles). Under normal conditions, the blue dot is near 0 (representing AA), 0.5 (representing AB) and 1 (representing BB). Log R ratio =  $\log 2$  (copy number of target fragment/copy number of the sample as a whole [generally 2]). Automated detection of copy number changes was carried out using the cnvPartition algorithm (versions 1.2.1 to 3.1.6) (CNVPartition, RRID:SCR\_010925) in KaryoStudio software (Illumina, San Diego, CA, United States). All identified abnormalities were further characterized by visual inspection of the Log R and B allele frequency chromosomal plots. Chromosomal deletion segments greater than 100 kb in size and chromosomal duplication segments greater than 200 kb in size were reported. The results were interpreted by referring to the DECIPHER (DECIPHER, RRID:SCR\_006552), Database of Genomic Variants (Database of Genomic Variants, RRID: SCR\_007000), OMIM (OMIM, RRID:SCR\_006437) databases, and literature screening.

# **WGS and Bioinformatics**

To further characterize the chromosome variation, low coverage WGS was carried out using genomic DNA from the proband. The WGS was performed by FindRare Medical Technology Co., LTD. (Beijing, China). Briefly,  $2 \mu g$  genomic DNA was randomly broken into fragments of approximately 300 bp by Covaris. These fragments were end-repaired and A-tailed, followed by the ligation to oligonucleotide adapters to prepare DNA libraries. Next, the qualified DNA was sequenced using the Illumina HiSeq Xten PE150 platform (Illumina HiSeq X Ten, RRID:SCR\_016385) (Illumina, San Diego, CA, United States) using the paired-end sequencing approach.

High-quality paired-end reads were aligned to UCSC h19 human reference genome using Burrows-Wheeler

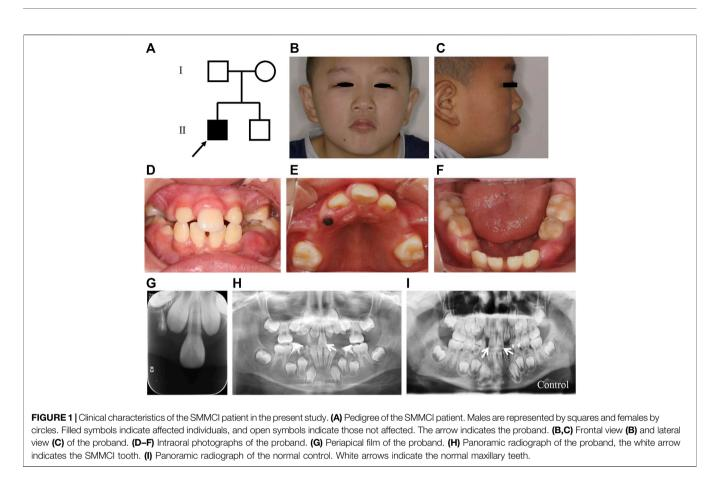

Aligner (BWA, RRID:SCR\_010910) (Li and Durbin, 2009) with the default parameters. Then SNP and indel detection was performed using the GATK (GATK, RRID: SCR\_001876) (McKenna et al., 2010), copy number variations (CNV) were identified using the CNVnator (CNVnator, RRID:SCR\_010821) (Abyzov et al., 2011), and structural variants (SV) were detected using the CREST (CREST, RRID:SCR\_005257) (Chen et al., 2016), followed by variations annotation using the Annovar (Wang et al., 2010). Copy Number (log2 ratio) was calculated by normalization to a reference, which is the whole-genome sequencing results of internal normal peripheral blood sample (1600174H). Copy Number (log2 ratio) = log2 (copy number of target fragment)-1. When Copy Number (log2 ratio) is equal to 0, which represents the normal condition (Copy Number = 2). When Copy Number (log2ratio) is equal to -1, which represents the heterozygous deletion (Copy Number = 1). When Copy Number (log2 ratio) is less than or equal to -2, which represents the homozygous deletion (Copy Number = 0). Furthermore, screening and filtration of the variants were performed based on the proband's clinical phenotypes. Variants' pathogenicity was assessed according to Standards and guidelines for the interpretation of sequence variants published by the American College of Medical Genetics and Genomics (ACMG) in 2015. The variants were named according to the HGVS nomenclature.

# RESULTS

# **Clinical Findings of the SMMCI Patient**

The proband was an 8-year-old boy presenting a typical SMMCI phenotype from a non-consanguineous family. The weight and height of the patient was 129 cm (25th centile) and 30 kg (50th-75th centile) respectively. Previous dental treatment history showed that there was no dental traumatic history and dental extraction history of the maxillary anterior teeth. The proband's parents were not consanguineous. There were no unexpected serious adverse events and no drug-related adverse events throughout the pregnancy. The family members' medical history revealed no significant systematic disease, allergy, or use of medication. Following a detailed examination by a dentist, SMMCI syndrome was diagnosed.

The pedigree of the patient contained four family members without similar manifestation (**Figure 1A**), indicating a sporadic feature of the case. Tonsillectomy and nasal polypectomy were performed when the patient was 6 years old. In addition, at 7 years old, surgery for correction of eyelid ptosis was performed. However, the feature of mild ptosis was still present after surgery (**Figure 1B**). The extraoral photographs revealed that the proband had a characteristic, arch-shaped upper lip and an indistinct philtrum (**Figures 1B,C**). Besides, protruding ears were also shown (**Figures 1B,C**).

Oral examination showed that the patient was in mixed dentition,

middle of the midline (Figures 1D,E), which was quite different from

the normal two mandible control incisors (Figure 1F). Notably, the

of the normal central incisor and was symmetrical (Figure 1D). In

addition, many primary teeth were premature loss, including primary

maxillary and mandible canines and molars. Furthermore, the patient lacked the fraenulum of the upper lip and incisive papilla (Figures

1D,E). Narrowing upper dental arch and high vault were also shown in the patient and the midpalatal ridge was prominent (Figure 1E).

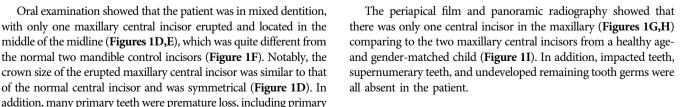

# **Molecular Analysis**

To explore the pathogenic mechanism of the sporadic case, mutation analysis of the SHH gene was first performed, which was the most reported gene been associated with SMMCI. The

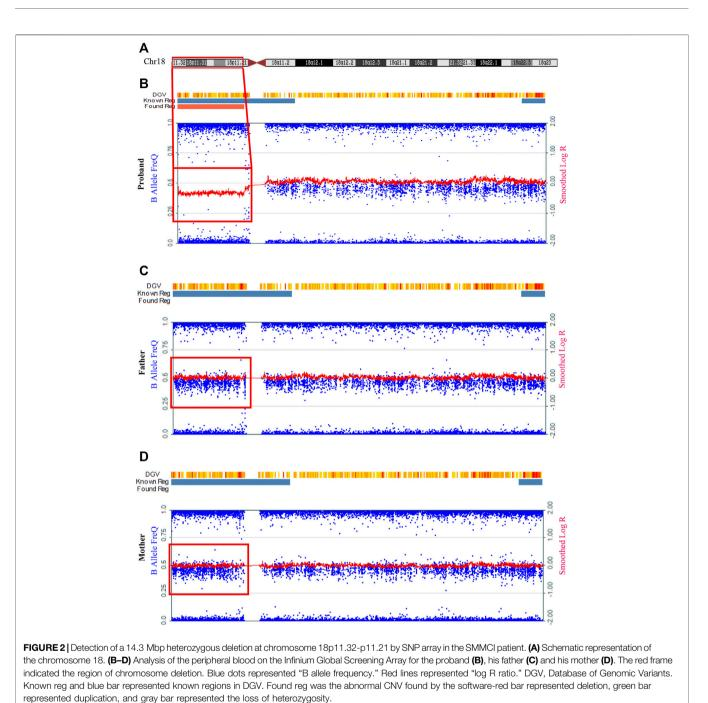

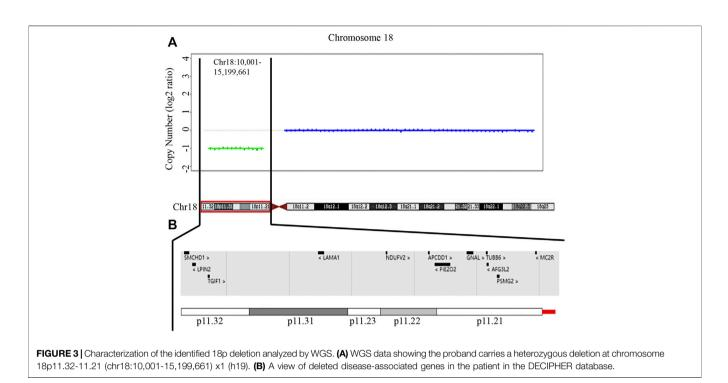

coding region and adjacent intron boundaries of the *SHH* gene were amplified by PCR followed by direct sequencing. However, no mutation was detected (data not shown).

SNP array analysis was then performed to investigate the underlying pathogenic mechanism of the SMMCI patient. An approximately 14.3 Mbp heterozygous deletion was identified in chromosome 18 (chr18:85,037-14,378,579, corresponding to 18p11.32p11.21) in the proband (**Figures 2A,B**), which was classified as pathogenic. No abnormality was found in other chromosomes (**Supplementary Figures**). While this heterozygous deletion was not detected in the unaffected parents (**Figures 2C,D**), which was consistent with the phenotype of the family members, indicating that the mutation carried by the proband is a *de novo* mutation.

To further analyse the molecular characterization of the chromosomal deletion, whole-genome sequencing was further performed. 674,240,728 clean reads were generated, with a genome mapping rate of approximately 99.744%, and the average depth of sequencing was 29.032X. Copy Number (log2 ratio) of chromosome 18p is equal to -1, which represents the heterozygous deletion (Copy Number = 1). Except for chromosome X and Y, the Copy Number (log2 ratio) of the other genomic regions is equal to 0, which represents the normal condition (Copy Number = 2) (Supplementary Figures). Therefore, WGS data showed the proband carried a chr18:10001-15199661, heterozygous deletion from corresponding to chromosome 18p11.32-11.21 (Figure 3A). No abnormality was found in other chromosomes (Supplementary Figures). The whole short arm of chromosome 18 is almost deleted (Figures 3A,B). 194 genes were involved in the region. By retrieving the DECIPHER ((DECIPHER, RRID:SCR\_006552)) database, the UniProtKB

(UniProtKB, RRID:SCR\_004426) database, ClinVar (ClinVar, RRID:SCR 006169) database, and the Online Mendelian Inheritance in Man (OMIM, RRID:SCR\_006437) database, we found that 68 were protein-coding genes, 25 were likely dosagesensitive genes, and 12 had been shown to be associated with diseases. They were structural maintenance of chromosomes flexible hinge domain containing 1 gene (SMCHD1), lipin 2 gene (LPIN2), TGFB induced factor homeobox 1 gene (TGIF1), laminin subunit alpha 1 gene (LAMA1), NADH: ubiquinone oxidoreductase core subunit V2 gene (NDUFV2), down-regulated 1 gene (APCDD1), piezo type APC mechanosensitive ion channel component 2 gene (PIEZO2), G protein subunit alpha L gene (GNAL), tubulin beta 6 class V gene (TUBB6), AFG3 like matrix AAA peptidase subunit 2 gene (AFG3L2), proteasome assembly chaperone 2 gene (PSMG2), and melanocortin 2 receptor gene (MC2R), respectively. The main functions and associated diseases of the above 12 genes were summarized in Table 1. Among them, TGIF1 mutation has been reported to cause SMMCI or HPE (Gripp et al., 2000). TGIF1 regulates the NODAL/TGF-β signal pathway to maintain the delicate balance between SHH and GLI3 levels (Taniguchi et al., 2012). While there was no report on other 11 genes to cause abnormalities that were similar to the clinical phenotype of SMMCI.

An extensive literature review had been made and the previously reported chromosomal abnormalities and gene mutations associated with SMMCI were summarized in **Tables 2**, **3**, respectively. The literature search was carried out using the PubMed database (PubMed, RRID:SCR\_004846) without temporal limitations. The literature retrieval formula was "[(((solitary median maxillary central incisor) OR (SMMCI)) OR (single central incisor)) OR (single upper

| Genes    | Functions  | Diseases  |  |
|----------|--|---|--|
| SMCHD1   | Non-canonical member of the structural maintenance of chromosomes (SMC) protein family, mediating epigenetic silencing by regulating chromatin architecture              | Facioscapulohumeral muscular dystrophy 2 (FSHD2) and Bosma arhinia microphthalmia syndrome (BAMS)   |  |
| LPIN2    | Magnesium-dependent phosphatidate phosphatase enzyme, regulating fatty<br>acids metabolism and lipid metabolism  | Majeed syndrome (MJDS)  |  |
| TGIF1    | Active transcriptional corepressor of SMAD2, linking the nodal signaling pathway to the bifurcation of the forebrain and the establishment of ventral midline structures | Holoprosencephaly 4 (HPE4)  |  |
| LAMA1    | Mediating the attachment, migration, and organization of cells into tissues<br>during embryonic development by interacting with other extracellular matrix<br>components | Poretti-Boltshauser syndrome (PTBHS)  |  |
| NDUFV2   | Core subunit of the mitochondrial membrane respiratory chain NADH dehydrogenase (Complex I)  | Mitochondrial complex I deficiency, nuclear type 7 (MC1DN7)   |  |
| APCDD1   | Negative regulator of the Wnt signaling pathway, inhibiting Wnt signaling in a cell-autonomous manner  | Hypotrichosis 1 (HYPT1)   |  |
| PIEZ O 2 | Component of a mechanosensitive channel required for rapidly adapting<br>mechanically activated (MA) currents  | Arthrogryposis, distal (DA), Marden-Walker syndrome (MWKS), and<br>Arthrogryposis, distal, with impaired proprioception and touch (DAIPT) |  |
| GNAL     | Modulators or transducers in various transmembrane signaling systems   | Dystonia 25 (DYT25)   |  |
| TUBB6    | Major constituent of microtubules  | Facial palsy, congenital, with ptosis and velopharyngeal dysfunction (FPVEPD)   |  |
| AFG3L2   | ATP-dependent protease, mediating axonal and neuron development  | Spinocerebellar ataxia 28 (SCA28), Spastic ataxia 5, autosomal recessive (SPAX5), and Optic atrophy 12 (OPA12)                            |  |
| PSMG2    | Chaperone protein promoting assembly of the 20S proteasome   | Proteasome-associated autoinflammatory syndrome 4   |  |
| MC2R     | Receptor for corticotropin (ACTH)  | Glucocorticoid deficiency 1 (GCCD1)   |  |

central incisor)) OR (a single maxillary incisor]." The retrieved literature were then imported into Endnote X9 software (EndNote, RRID:SCR\_014001) for rechecking and duplicate references were removed. By reading the title and preliminarily screening the abstract, we excluded the literature that does not meet the theme. All literature meeting inclusion criteria were carefully read, including the whole text and references. So far, 30 chromosomal structural abnormalities have been reported until now. These include 18p deletion, 7q deletion, 22q deletion, with 18p and 7q deletions being the most frequent ones, 32% (8 out of the 25 individuals) and 28% (7 out of the 25 individuals) respectively. We included the present case in Table 2. Furthermore, 18 different genetic variants were identified in 11 different genes (see Table 3), the majority of which were found in the SHH gene. Mutations in this gene have most frequently been associated with SMMCI as they were reported in 5 out of the 12 individuals. In addition, SIX3 was reported in 3 out of the 12 individuals, COL4A2 was reported in 2 out of the 12 individuals and TGIF1 was reported in 1 out of the 12 individuals.

# DISCUSSION

In the study, a heterozygous deletion at the chromosome 18p region that includes the *TGIF1* gene was identified in one Chinese family with a typical SMMCI phenotype. The identified chromosomal variant was not detected in the unaffected parents, indicating it was a *de novo* mutation.

SMMCI is a complex disorder consisting of multiple, mainly midline defects of development resulting from unknown factor(s) operating in the uterus about the 35th-38th day(s) from conception (Hall et al., 1997). However, the clear pathogenesis of SMMCI remains uncertain. The odontogenic epithelium appeared on the 35th day in the uterus and it diffused medially and distally to form the maxillary dental lamina (Hall et al., 1997). It was estimated that at this time the normal lateral growth of the maxillae and orbits, together with the other midline structures in the region appears to have slowed or ceased for reasons unknown, leading to the left and right dental laminae fuse prematurely in the midline, thereby preventing the normal formation of the two tooth germs for the left and right central incisors and their intervening bone and soft tissue (Nanni et al., 2001). The SMMCI tooth is precisely located in the midline of the maxillary and it appears to be of the two distal halves of the left and right central incisor teeth. Therefore, it was considered that the dental lamina had fused prematurely in the midline, resulting in apposition and fusion of the forming tooth buds (Nanni et al., 2001).

SMMCI syndrome has an autosomal condition inheritance; however, its reported genetic pathogenesis is very heterogeneous. A variety of chromosomal structural abnormalities can lead to SMMCI (see Table 2). Deletions on chromosomes 7, 18, and 22 have been reported, with 18p and 7q deletions being the most frequent ones. Consistent with previous reports, a heterozygous deletion at the chromosome 18p region was identified by SNP array and confirmed by WGS in the present study. It is not hard to explain because this chromosomal region (at 18p11.31) harbors the HPE gene, TGIF1 (Gripp et al., 2000). SMMCI patients combined with chromosomal abnormalities typically presented with microcephaly, short stature, and (or) growth hormone deficiency. In addition, hypotelorism, delayed speech, and intellectual disability were also shown in some patients. Wester et al. (2006) had summarized seven patients' clinical symptoms combined with 18p deletion and found

### TABLE 2 | Chromosomal abnormalities associated with SMMCI (not HPE) and its main clinical findings

| Chromosomal abnormality                 | Main clinical manifestations   | Reference               |  |
|---|--|-------------------------|--|
| 18p deletion                            | SMMCI, microcephaly, short stature, growth retardation, delayed speech, mild conductive hearing loss   | Dolan et al. (1981)     |  |
| 18p deletion                            | SMMCI, short stature, intellectual disability  | Aughton et al. (1991)   |  |
| 18p deletion                            | SMMCI, anterior nasal stenosis, hypotelorism, growth hormone deficiency, thyroid hormones deficiencies,  | Hui et al. (1995)       |  |
| 18p deletion                            | delayed speech<br>SMMCI, growth hormone deficiency, pituitary dysplasia  | Taine et al. (1997)     |  |
| 18p deletion; 15p deletion              | SMMCI, microcephaly, short stature, frontal lobes dysplasia, small sella turcica, intellectual disability, delayed speech, alopecia universalis, scoliosis   | Kantaputra et al. (2006 |  |
| 18p11.2 deletion                        | SMMCI, anterior nasal stenosis, short stature, growth hormone deficiency, ectopic posterior pituitary,<br>delayed speech, absence seizures   | Naudi and Fung, (2007   |  |
| 18p11 deletion                          | SMMCI, amblyopia, mild intellectual disability   | Poelmans et al. (2015)  |  |
| 18p deletion; 4q duplication            | SMMCI, short stature, mild intellectual disability, Beckwith–Wiedemann syndrome  |                         |  |
| 18p11.21 deletion                       | SMMCI, ptosis, protruding ears   | The present study       |  |
| ing 18                                  | SMMCI, submucous cleft palate, congenital pyriform aperture stenosis, hypotelorism, microcephaly, short stature, growth hormone deficiency   | Tavin et al. (1994)     |  |
| nosaicism ring 18                       | SMMCI, deviation of nasal septum/narrow nasal cavity, <i>columella</i> dysplasia, hypotelorism, microcephaly,  | Balci et al. (2011)     |  |
|   | short stature, growth hormone deficiency, frontotemporal atrophy, large cisterna magna, intellectual disability, autistic features, fusion of C2–C3 vertebrae, cryptorchidism, small penis   | 200. of all (2011)      |  |
| 7q36 deletion                           | SMMCI, hypotelorism, microcephaly, short stature, growth retardation, intellectual disability  | Masuno et al. (1990)    |  |
| 7q36 deletion                           | SMMCI, hypotelorism, esotropia, microcephaly, short stature, growth retardation, severe intellectual<br>disability, scoliosis  |                         |  |
| 7q36 deletion                           | SMMCI, microcephaly, growth retardation  | Frints et al. (1998)    |  |
| 7q36 deletion                           | SMMCI, choanal stenosis, microcephaly, mild intellectual disability  |                         |  |
| 7g deletion                             | SMMCI, microcephaly, hypertrophy of tonsil, nasal polyp  | Moog et al. (2001)      |  |
| 7g deletion                             | SMMCI, lumbosacral dysplasia, subcutaneous lumbosacral mass  | Tubbs and Oakes (200    |  |
| ,<br>7q36 deletion; 5q duplication      | SMMCI, choanal atresia, hypotelorism, ptosis, microcephaly, short stature, severe intellectual disability, small penis   | Poelmans et al. (2015)  |  |
| 22q11 deletion                          | SMMCI, midnasal stenosis, hypotelorism, microcephaly, short stature, Velocardiofacial syndrome<br>(velopharyngeal incompetence)  | Hall et al. (1997)      |  |
| 22q11.2 deletion                        | SMMCI, deviation of nasal septum/narrow nasal cavity, DiGeorge syndrome  | Yang et al. (2005)      |  |
| 22q11 deletion                          | SMMCI, Velocardiofacial syndrome, obstructive sleep apnea  | Oberoi and Vargervik    |  |
| 22q11 deletion                          | solitary median mandibular central incisor, cleft palate, Velocardiofacial syndrome  | (2005)                  |  |
| 47,XXX                                  | SMMCI, bifid uvula, hypotelorism, intellectual disability, epilepsy, patent ductus arteriosus  | Miura et al. (1993)     |  |
| 1q duplication; 6q deletion             | SMMCI, hypertelorism, microcephaly, growth retardation, corpus callosum dysgenesis, intellectual disability, seizures  | Chen et al. (2012)      |  |
| 1p31.3 duplication                      | SMMCI, deviation of the nasal septum, delayed myelin degeneration, deep sulci in cerebral hemispheres, delayed speech, intellectual disability, epilepsy   | Yu et al. (2021)        |  |
| 2q21.2 deletion; 20p12.1<br>duplication | SMMCI, hypertelorism, convergent strabismus, short stature, growth hormone deficiency, growth<br>retardation, empty sella, panhypopituitarism, mild intellectual disability, hypothyroidism, absence of<br>puberty, inner genitals dysplasia | Szakszon et al. (2012)  |  |

that the clinical phenotypes of the patients varied greatly due to the size and breakpoints of deletion. In addition, different phenotypes could be shown with the same genotype. One of these reported cases with the same cytogenetic aberrations as the proband in the present study showed a quite different phenotype with the proband, with hypertelorism and muscular hypotonia and ptosis, but absent SMMCI (Wester et al., 2006). The relationship between genotype and phenotype of SMMCI still needs further exploration.

In addition, some other genetic variants were identified in SMMCI (see **Table 3**). Heterozygous mutations in the SHH on chromosome 7q36.3 have most frequently been associated with SMMCI, 41.7% (5 out of the 12 individuals). Furthermore, some genetic variants in other different genes, including SIX3, TGIF1, COL4A2, DISP1, ZIC2, PTCH1, ASLX1, SMO, PLD2, and P2RY13, have also been detected in SMMCI. In the present study, a 14.3 Mbp heterozygous deletion at chromosome 18p11.32-p11.21 was

identified in the proband and 194 genes were involved in the chromosome region. Among them, 12 genes had been shown to be associated with diseases, including *TGIF1*. *TGIF1* mutation had been detected in SMMCI or holoprosencephaly (HPE) patients (Gripp et al., 2000). TGIF1 regulates the NODAL signal pathway, thereby maintaining an appropriate balance between SHH and GLI3 levels (Taniguchi et al., 2012). It is widely reported that defects on SHH protein or in its signal pathway could lead to HPE. While the relationship of SMMCI to the genes currently implicated in the pathogenesis of HPE (*SHH*, *ZIC2*, *SIX3*, *TGIF1*, and *DKK1*) is still unclear.

Both the parents of the proband and the proband considered that the quality of life was not affected by the phenotype. However, SMMCI is a risk factor of HPE. Therefore, genetic counseling and prenatal diagnosis were recommended for the patient and his family members in the future. As for the SMMCI tooth, orthodontic

| TABLE 3   Sequence variations found in SMMCI (not HPE) and its main clinic |
|--|
|--|

| Gene   | Nucleotide variation | Main clinical manifestations   | Reference                            |
|--------|----------------------|--|--------------------------------------|
| SHH    | c.331A > T p.I111F   | SMMCI, choanal stenosis  | Nanni et al. (2001)                  |
| SHH    | c.331A > T p.I111F   | SMMCI, choanal stenosis, slow learner  |                                      |
| SHH    | c.995T > C p.V332A   | SMMCI, choanal stenosis, hypotelorism, microcephaly, patent ductus arteriosus, premaxillary region dysplasia                                     | Dubourg et al. (2004)                |
| SHH    | c.995T > C p.V332A   | SMMCI, cleft palate, hypotelorism, short stature, corpus callosum dysplasia, colpocephaly  |                                      |
| SHH    | c.420C > G p.H140Q   | SMMCI, hypotelorism, microcephaly, neurohypophyseal tumor  | Ribeiro and Richieri-Costa<br>(2005) |
| SIX3   | c.686C > T p.P229L   | SMMCI, hypotelorism  | El-Jaick et al. (2007)               |
| SIX3   | c.109G > T p.G37C    | SMMCI, cleft lip/palate, choanal atresia, ptosis, coloboma, microcephaly, short stature, mild intellectual disability, ventricular septal defect | Poelmans et al. (2015)               |
| TGIF1  | c.83C > G p.S28C     | SMMCl, congenital nasal pyriform aperture stenosis, hypotelorism, microcephaly, growth retardation, corpus callosum dysplasia                    | Gripp et al. (2000)                  |
| COL4A2 | c.3896G > A p.G1299E | SMMCI, congenital nasal pyriform aperture stenosis, microcephaly, growth retardation,<br>schizencephaly, dermoid cyst                            | Gazdagh et al. (2017)                |
| COL4A2 | c.3896G > A p.G1299E | SMMCI, delayed speech, dermoid cyst  |                                      |
| DISP1  | c.4049delC p.S1350fs | SMMCI, choana stenosis, coloboma of iris and retina, microcephaly, growth hormone deficiency,  | Garcia Rodriguez et al.              |
| ZIC2   | c.80C > T p.A27V     | growth retardation, corpus callosum dysplasia, delayed speech, epilepsy, central diabetes insipidus  | (2019)                               |
| PTCH1  | c.109G > T p.G37W    |  |                                      |
| SIX3   | c.514G > A p.A172T   |  |                                      |
| ASLX1  | c.583G > A p.A195T   |  |                                      |
| SMO    | c.1265G > A p.G422E  | SMMCI, congenital nasal pyriform aperture stenosis   | Zatonski et al. (2020)               |
| PLD2   | c.956delA p.Q319fs   |  |                                      |
| P2RY13 | c.615G > A p.W205*   |  |                                      |

treatment combined with prosthetic treatment may be a reasonable option for the long-term treatment when the patient is an adult.

In summary, a heterozygous deletion at the 18p chromosomal region that includes the *TGIF1* gene was identified in one Chinese patient with a typical SMMCI phenotype. Our finding indicates that the *de novo* 18p deletion resulted in the SMMCI phenotype in the present study. Our results provide new genetic evidence that structural abnormality in chromosome 18p contributes to SMMCI. Our finding extends the genetic spectrum of SMMCI and might contribute to the genetic diagnosis and genetic counseling of families with SMMCI. However, there are 194 genes in this chromosomal region. Whether other genes are involved in the regulation of craniomaxillofacial development still needs further exploration.

# DATA AVAILABILITY STATEMENT

The datasets presented in this study can be found in NCBI Sequence Read Archive with the accession number PRJNA764834.

# ETHICS STATEMENT

The studies involving human participants were reviewed and approved by the Ethical Committee of Peking University School and Hospital of Stomatology (issue number: PKUSSIRB-201840184). Written informed consent to participate in this study was provided by the participants' legal guardian/next of kin. Written informed consent was obtained from the minor(s)' legal guardian/next of kin for the publication of any potentially identifiable images or data included in this article.

# **AUTHOR CONTRIBUTIONS**

JL contributed to conception, design, data acquisition, drafted and critically revised the manuscript; DL contributed to data acquisition and interpretation; YL contributed to data acquisition and interpretation; CZ contributed to the conception, design, data analysis, and critical revision of the manuscript; SZ contributed to design and critically revised the manuscript. All of the authors have read and approved the final manuscript.

# **FUNDING**

This work was supported by the National Natural Science Foundation of China (grant number 81771053), National Natural Science Foundation of China Youth Fund Project (grant number 82001029), and Peking University School and Hospital of Stomatology Science Foundation for Young Scientists (grant number PKUSS20160105).

# ACKNOWLEDGMENTS

We are grateful to all the participants in this study.

# SUPPLEMENTARY MATERIAL

The Supplementary Material for this article can be found online at: https://www.frontiersin.org/articles/10.3389/fgene.2022.780930/full#supplementary-material

# REFERENCES

- Abyzov, A., Urban, A. E., Snyder, M., and Gerstein, M. (2011). CNVnator: an Approach to Discover, Genotype, and Characterize Typical and Atypical CNVs from Family and Population Genome Sequencing. *Genome Res.* 21 (6), 974–984. doi:10.1101/gr.114876.110
- Aughton, D. J., AlSaadi, A. A., and Transue, D. J. (1991). Single Maxillary Central Incisor in a Girl with del(18p) Syndrome. J. Med. Genet. 28 (8), 530–532. doi:10.1136/jmg.28.8.530
- Balci, S., Tümer, C., Karaca, Ç., and Bartsch, O. (2011). Familial Ring (18) Mosaicism in a 23-Year-Old Young Adult with 46,XY,r(18) (:p11-->q21:)/ 46,XY Karyotype, Intellectual Disability, Motor Retardation and Single Maxillary Incisor and in His Phenotypically normal Mother, Karyotype 47,XX,+r(18)(:p11-->q21:)/46,XX. Am. J. Med. Genet. 155 (5), 1129–1135. doi:10.1002/ajmg.a.33868
- Chen, C. P., Lin, S. P., Su, Y. N., Chern, S. R., Su, J. W., Lee, C. C., et al. (2012). Partial Trisomy 1q (1q42.13-->qter) and Partial Monosomy 6q (6q27-->qter) in a Girl with Single Median Maxillary central Incisor, Corpus Callosum Dysgenesis and Developmental Delay. *Genet. Couns.* 23 (4), 447–455.
- Chen, X., Schulz-Trieglaff, O., Shaw, R., Barnes, B., Schlesinger, F., Källberg, M., et al. (2016). Manta: Rapid Detection of Structural Variants and Indels for Germline and Cancer Sequencing Applications. *Bioinformatics* 32 (8), 1220–1222. doi:10.1093/bioinformatics/btv710
- Dolan, L. M., Willson, K., and Wilson, W. G. (1981). 18p-- Syndrome with a Single Central Maxillary Incisor. J. Med. Genet. 18 (5), 396–398. doi:10.1136/ jmg.18.5.396
- Dubourg, C. I., Lazaro, L. I., Pasquier, L., Bendavid, C., Blayau, M., Duff, F. L., et al. (2004). Molecular Screening ofSHH,ZIC2,SIX3, andTGIF Genes in Patients with Features of Holoprosencephaly Spectrum: Mutation Review and Genotype-Phenotype Correlations. *Hum. Mutat.* 24 (1), 43–51. doi:10.1002/ humu.20056
- El-Jaick, K. B., Fonseca, R. F., Moreira, M. A., Ribeiro, M. G., Bolognese, A. M., Dias, S. O., et al. (2007). Single Median Maxillary Central Incisor: New Data and Mutation Review. *Birth Defects Res. A: Clin. Mol. Teratology* 79 (8), 573–580. doi:10.1002/bdra.20380
- Fallet-Bianco, C. (2018). Neuropathology of Holoprosencephaly. Am. J. Med. Genet. C Semin. Med. Genet. 178 (2), 214–228. doi:10.1002/ajmg.c.31623
- Frints, S. G., Schrander-Stumpel, C. T., Schoenmakers, E. F., Engelen, J. J., Reekers, A. B., Van den Neucker, A. M., et al. (1998). Strong Variable Clinical Presentation in 3 Patients with 7q Terminal Deletion. *Genet. Couns.* 9 (1), 5–14.
- Garcia Rodriguez, R., Garcia Cruz, L., Novoa Medina, Y., Garcia Delgado, R., Perez Gonzalez, J., Palma Milla, C., et al. (2019). The Solitary Median Maxillary Central Incisor (SMMCI) Syndrome: Associations, Prenatal Diagnosis, and Outcomes. *Prenatal Diagn.* 39 (6), 415–419. doi:10.1002/pd.5451
- Gazdagh, G. E., Sangra, M., Butler, S., and Whiteford, M. L. (2017). Occurrence of Nasal Dermoid Cysts in a Family with a Single Maxillary Median Central Incisor: Extending the Clinical Spectrum. *Clin. Dysmorphol.* 26 (4), 238–242. doi:10.1097/MCD.00000000000187
- Gripp, K. W., Wotton, D., Edwards, M. C., Roessler, E., Ades, L., Meinecke, P., et al. (2000). Mutations in TGIF Cause Holoprosencephaly and Link NODAL Signalling to Human Neural Axis Determination. *Nat. Genet.* 25 (2), 205–208. doi:10.1038/76074
- Hall, R. K., Bankier, A., Aldred, M. J., Kan, K., Lucas, J. O., and Perks, A. G. B. (1997). Solitary Median Maxillary Central Incisor, Short Stature, Choanal Atresia/Midnasal Stenosis (SMMCI) Syndrome. Oral Surg. Oral Med. Oral Pathol. Oral Radiol. Endodontology 84 (6), 651–662. doi:10.1016/s1079-2104(97)90368-1
- Hall, R. K. (2006). Solitary Median Maxillary central Incisor (SMMCI) Syndrome. Orphanet J. Rare Dis. 1, 12. doi:10.1186/1750-1172-1-12
- Hui, Y., Friedberg, J., and Crysdale, W. S. (1995). Congenital Nasal Pyriform Aperture Stenosis as a Presenting Feature of Holoprosencephaly. *Int. J. Pediatr. Otorhinolaryngol.* 31 (2-3), 263–274. doi:10.1016/0165-5876(94)01096-g
- Kantaputra, P. N., Limwongse, C., Tochareontanaphol, C., Mutirangura, A., Mevatee, U., and Praphanphoj, V. (2006). Contiguous Gene Syndrome of Holoprosencephaly and Hypotrichosis Simplex: Association with an 18p11.3 Deletion. Am. J. Med. Genet. 140A (23), 2598–2602. doi:10.1002/ ajmg.a.31386

- Li, H., and Durbin, R. (2009). Fast and Accurate Short Read Alignment with Burrows-Wheeler Transform. *Bioinformatics* 25 (14), 1754–1760. doi:10.1093/ bioinformatics/btp324
- Marini, M., Cusano, R., De Biasio, P., Caroli, F., Lerone, M., Silengo, M., et al. (2003). Previously Undescribed Nonsense Mutation in SHH Caused Autosomal Dominant Holoprosencephaly with Wide Intrafamilial Variability. Am. J. Med. Genet. 117A (2), 112–115. doi:10.1002/ajmg.a.10163
- Masuno, M., Fukushima, Y., Sugio, Y., Ikeda, M., and Kuroki, Y. (1990). Two Unrelated Cases of Single Maxillary Central Incisor with 7q Terminal Deletion. *Jap J. Hum. Genet* 35 (4), 311–317. doi:10.1007/BF01883753
- McKenna, A., Hanna, M., Banks, E., Sivachenko, A., Cibulskis, K., Kernytsky, A., et al. (2010). The Genome Analysis Toolkit: A MapReduce Framework for Analyzing Next-Generation DNA Sequencing Data. *Genome Res.* 20 (9), 1297–1303. doi:10.1101/gr.107524.110
- Miura, M., Kato, N., Kojima, H., and Oguchi, H. (1993). Triple-X Syndrome Accompanied by Single Maxillary Central Incisor: Case Report. *Pediatr. Dent* 15 (3), 214–217.
- Monteagudo, A. (2020). Holoprosencephaly. Am. J. Obstet. Gynecol. 223 (6), B13-b16. doi:10.1016/j.ajog.2020.08.178
- Moog, U., De Die-Smulders, C. E., Schrander-Stumpel, C. T., Engelen, J. J., Hamers, A. J., Frints, S., et al. (2001). Holoprosencephaly: The Maastricht Experience. *Genet. Couns.* 12 (3), 287–298.
- Nanni, L., Ming, J. E., Du, Y., Hall, R. K., Aldred, M., Bankier, A., et al. (2001). SHH Mutation Is Associated with Solitary Median Maxillary central Incisor: a Study of 13 Patients and Review of the Literature. *Am. J. Med. Genet.* 102 (1), 1–10. doi:10.1002/1096-8628(20010722)102:1<1:aid-ajmg1336>3.0.co;2-u
- Naudi, A. B., and Fung, D. E. (2007). A Child with 18p-Syndrome: A Case Report. Spec. Care Dentistry 27 (1), 12–14. doi:10.1111/j.1754-4505.2007.tb00321.x
- Oberoi, S., and Vargervik, K. (2005). Velocardiofacial Syndrome with Single Central Incisor. *Am. J. Med. Genet.* 132A (2), 194–197. doi:10.1002/ ajmg.a.30434
- Poelmans, S., Kawamoto, T., Cristofoli, F., Politis, C., Vermeesch, J., Bailleul-Forestier, I., et al. (2015). Genotypic and Phenotypic Variation in Six Patients with Solitary Median Maxillary central Incisor Syndrome. Am. J. Med. Genet. 167 (10), 2451–2458. doi:10.1002/ajmg.a.37207
- Ribeiro, L. A., and Richieri-Costa, A. (2005). Single Median Maxillary Central Incisor, Hypophyseal Tumor, andSHH Mutation. *Am. J. Med. Genet.* 136A (4), 346–347. doi:10.1002/ajmg.a.30625
- Szakszon, K., Felszeghy, E., Csízy, I., Józsa, T., Káposzta, R., Balogh, E., et al. (2012). Endocrine and Anatomical Findings in a Case of Solitary Median Maxillary Central Incisor Syndrome. *Eur. J. Med. Genet.* 55 (2), 109–111. doi:10.1016/ j.ejmg.2011.11.002
- Taine, L., Goizet, C., Wen, Z. Q., Chateil, J. F., Battin, J., Saura, R., et al. (1997). 18p Monosomy with Midline Defects and a De Novo Satellite Identified by FISH. *Ann. Genet.* 40 (3), 158–163.
- Taniguchi, K., Anderson, A. E., Sutherland, A. E., and Wotton, D. (2012). Loss of Tgif Function Causes Holoprosencephaly by Disrupting the SHH Signaling Pathway. *Plos Genet.* 8 (2), e1002524. doi:10.1371/journal.pgen.1002524
- Tavin, E., Stecker, E., and Marion, R. (1994). Nasal Pyriform Aperture Stenosis and the Holoprosencephaly Spectrum. *Int. J. Pediatr. Otorhinolaryngol.* 28 (2-3), 199–204. doi:10.1016/0165-5876(94)90012-4
- Tubbs, R. S., and Oakes, W. J. (2004). Lumbosacral Agenesis and Anteroposterior Split Cord Malformation in a Patient with Single Central Maxillary Incisor: Case Report and Review of the Literature. J. Child. Neurol. 19 (7), 544–547. doi:10.1177/088307380401900613
- Wang, K., Li, M., and Hakonarson, H. (2010). ANNOVAR: Functional Annotation of Genetic Variants from High-Throughput Sequencing Data. Nucleic Acids Res. 38 (16), e164. doi:10.1093/nar/gkq603
- Wester, U., Bondeson, M.-L., Edeby, C., and Annerén, G. (2006). Clinical and Molecular Characterization of Individuals with 18p Deletion: A Genotype-Phenotype Correlation. Am. J. Med. Genet. 140A (11), 1164–1171. doi:10.1002/ ajmg.a.31260
- Yang, H. C., Shyur, S. D., Huang, L. H., Chang, Y. C., Wen, D. C., Liang, P. H., et al. (2005). DiGeorge Syndrome Associated with Solitary Median Maxillary Central Incisor. Asian Pac. J. Allergy Immunol. 23 (2-3), 159–163.
- Yu, F. F., Cui, Q., and Jiang, S. L. (2021). Solitary Median Central Incisor: Two Case Reports. Zhonghua Kou Qiang Yi Xue Za Zhi 56 (4), 374–376. doi:10.3760/ cma.j.cn112144-20201227-00634

Zatoński, T., Pazdro-Zastawny, K., Morawska-Kochman, M., Biela, M., Kołtowska, A., Rydzanicz, M., et al. (2020). Single Median Maxillary central Incisor Syndrome and Variant in SMO Gene Associated with SHH Pathway. *Int. J. Pediatr. Otorhinolaryngol.* 134, 110038. doi:10.1016/j.ijporl.2020.110038

Zhang, X., Liu, Y., Wang, X., Sun, X., Zhang, C., and Zheng, S. (2017). Analysis of Novel RUNX2 Mutations in Chinese Patients with Cleidocranial Dysplasia. *PLoS One* 12 (7), e0181653. doi:10.1371/journal.pone.0181653

**Conflict of Interest:** The authors declare that the research was conducted in the absence of any commercial or financial relationships that could be construed as a potential conflict of interest.

**Publisher's Note:** All claims expressed in this article are solely those of the authors and do not necessarily represent those of their affiliated organizations, or those of the publisher, the editors and the reviewers. Any product that may be evaluated in this article, or claim that may be made by its manufacturer, is not guaranteed or endorsed by the publisher.

Copyright © 2022 Li, Liu, Liu, Zhang and Zheng. This is an open-access article distributed under the terms of the Creative Commons Attribution License (CC BY). The use, distribution or reproduction in other forums is permitted, provided the original author(s) and the copyright owner(s) are credited and that the original publication in this journal is cited, in accordance with accepted academic practice. No use, distribution or reproduction is permitted which does not comply with these terms.