

Diagnostic value of oral "beefy red" patch in vitamin BI2 deficiency

Peiru Zhou¹ Hong Hua Zhimin Yan¹ Liwu Zheng² Xiaosong Liu¹

Department of Oral Medicine, Peking University School and Hospital of Stomatology, Beijing, China; 2Discipline of Oral Diagnosis and Polyclinics, Faculty of Dentistry, Prince Philip Dental Hospital, The University of Hong Kong, Hong Kong Special Administrative Region, China

Correspondence: Xiaosong Liu Department of Oral Medicine, Peking University School and Hospital of Stomatology, Beijing 100081, China Tel +86 10 8219 5806

Fax +86 10 8219 3402

Email songxiaoliu@aliyun.com

Liwu Zheng Discipline of Oral Diagnosis and Polyclinics, Faculty of Dentistry, Prince Philip Dental Hospital, The University of Hong Kong, Hong Kong Special Administrative Region, China Tel +852 2859 0558 Fax +852 2858 2532 Email lwzheng@hku.hk

Background: Vitamin B12 deficiency, which may cause serious neuropsychiatric damage, is common in the elderly. The non-specific clinical features of B12 deficiency and unreliable serum parameters make diagnosis difficult. We aimed to evaluate the value of oral "beefy red" patches as a clinical marker of B12 deficiency.

Methods: A diagnostic study was conducted in patients complaining of oral soreness, burning sensation, or severe recurrent oral ulcers. Patients underwent clinical examination and laboratory investigations, including complete blood count and estimation of serum B12, folate, iron, and ferritin levels. Resolution of clinical signs and symptoms after 1 month of B12 supplement was regarded as the diagnostic gold standard.

Results: Of 136 patients, 70 had B12 deficiency. Among these patients, the oral "beefy red" patch was observed in 61, abnormal mean corpuscular volume (MCV) was noted in 30, and serum cobalamin levels <200 and <350 pg/mL were seen in 59 and 67 cases, respectively. The "beefy red" patch demonstrated the highest diagnostic validity (Youden index 0.84) and reliability (consistency 91.9% [95% CI: 87.3%–96.5%]), followed by the serum cobalamin levels and MCV. The combination of "beefy red" patch with cobalamin <350 pg/mL exhibited better diagnostic value than the combination of "beefy red" patch with cobalamin <200 pg/mL, with accuracy of 0.81 vs 0.74 and reliability of 90.4% (95% CI: 85.5%-95.4%) vs 86.8% (95% CI: 81.1%-92.5%).

Conclusion: The combination of oral "beefy red" patch and serum cobalamin level <350 pg/mL appears to be useful for diagnosis of B12 deficiency.

Keywords: vitamin B12 deficiency, "beefy red" patch, oral manifestation, diagnosis

Introduction

Vitamin B12 (cobalamin) is an important coenzyme for DNA synthesis and erythrocyte production and differentiation, and is essential for normal neurological function. B12 deficiency may lead to megaloblastic anemia, epithelial abnormalities in the digestive tract mucosa, and severe neuropsychiatric damage. 1 Deficiency is common among the elderly, and the prevalence is known to increase with age. Cobalamin malabsorption is the primary cause of deficiency. About 10%–30% of the elderly^{3–5} and 30%–41.6% of sick and malnourished patients^{6,7} have low serum cobalamin levels. Patients with untreated clinical and subclinical B12 deficiency are at high risk of developing serious neurological disorders such as age-related brain atrophy and degeneration of the funiculi of the spinal cord. Patients with neurological impairment present with paresthesias, ataxia, and cognitive problems. 8 Furthermore, the risk of Alzheimer's disease is doubled in patients with hyperhomocysteinemia, which is partially attributable to low serum levels of cobalamin.9 Early disease recognition and treatment are therefore crucial for prevention of cobalamin deficiency-related central nervous system damage. However, the initial non-specific clinical features of cobalamin deficiency and the insidious progression of the condition make diagnosis difficult, particularly in elderly patients with multiple age-related disorders. 10 Although abnormal laboratory results may provide important evidence for confirmation of the disease, the commonly used cutoff for diagnosis of B12 deficiency (serum cobalamin level of <200 pg/mL) has poor sensitivity. 11-13 In Carmel and Agrawal's report, for example, 22%-35% of patients with B12 deficiency (mostly due to pernicious anemia) had normal serum cobalamin levels.¹² In such cases, measurements of serum homocysteine (Hcy) and methylmalonic acid (MMA) – by-products of the cobalamin metabolic pathway – are currently recommended for confirming B12 deficiency. However, serum Hcy and MMA have low or questionable specificity; moreover, serum Hcy level is influenced by lifestyle factors (smoking and alcohol or coffee consumption). 14,15 These tests are also expensive. and therefore it would be useful to have reliable clinical markers that could be used to identify patients who need further verification with Hcy or MMA determination.

A potentially useful clinical marker is oral mucosal change in B12 deficiency. The oral mucosa is composed of rapidly dividing cells, and is therefore susceptible to cobalamin deficiency-related disorders in DNA synthesis. The resulting changes in cell structure and the epithelial keratinization pattern¹⁶ precede some systemic symptoms.¹⁷ Hunter's glossitis, a well-known oral feature of B12 deficiency, presents as diffuse bright red patches ("beefy red" patches) initially and gradually progresses to atrophic glossitis.¹⁸ Lesions primarily occur on the dorsal and ventral surfaces and the margin of the tongue. The palatal, buccal, and labial mucosa may also be affected, with lesions presenting as areas of linear, band-like, or irregular erythema.^{16,19,20}

Only a few studies have focused on the value of the oral "beefy red" patch as an indicator of B12 deficiency. In the present study, we aimed to assess the validity and reliability of the oral "beefy red" patch as a clinical marker of B12 deficiency.

Methods

Participants

A diagnostic study was consecutively conducted among 143 adult patients (≥18 years) with complaints of oral soreness, burning sensation, or persistent severe recurrent oral ulcers over the past 6 months who were recruited from among the outpatients visiting the Department of Oral Medicine, Peking University School and Hospital of Stomatology during 2012 and 2014. Individuals with a history of cancer (except those

who had undergone gastrectomy for stomach cancer), gout, low serum potassium, or allergy to cyanocobalamin or cobalt were excluded.

All participants signed informed consent prior to inclusion in the study. The study protocol was approved by the Institutional Review Board of Peking University School and Hospital of Stomatology (PKUSSIRB-2012100409).

Procedures

Detailed medical history was recorded, including main complaints, general health condition, past medical history, and family history. Oral evaluation was performed by two clinicians who were trained by the principal investigator (HH). The presence of the oral "beefy red" patch was the main sign assessed.

All participants underwent laboratory investigations at an assigned clinical biochemical laboratory; the tests included complete blood count and estimation of serum levels of cobalamin, folate, iron, and ferritin. To confirm oral candidiasis, microorganism examinations (smear or salivary culture for Candida) were also carried out among the patients with oral red lesions. Candida-positive patients were prescribed a topical antifungal agent (nystatin) for 1 month, after which they were reassessed. Those who had complete resolution of symptoms and signs were diagnosed as having oral candidiasis alone and were assigned to the control group. Otherwise, the patients were regarded as having non-oral candidiasis disease or oral candidiasis combined with other diseases. To determine the real B12 deficiency, all subjects enrolled except for those with oral candidiasis alone were administered cobalamin supplements for 1 month. The patients who had complete resolution of clinical signs and symptoms were diagnosed as having had B12 deficiency and were assigned to the case group. The other patients were assigned to the control group, and further examinations (biopsy, immunological tests, and trace elements examination, if necessary) were conducted for their definitive diagnosis (Figure 1).

In general, the daily requirement for cobalamin in adult is 2 μ g. Most excessive cobalamin is stored in the liver with about 4,000–5,000 μ g. ²¹ According to the US Institute of Medicine, 100 μ g of daily cobalamin supplement is recommended to those over 50 years of age to maintain cobalamin levels, and no tolerable upper intake levels of cobalamin is set. ²² Therefore, following the above mentioned rules and based on the findings of previous study, ¹⁹ the subjects were administered a daily intramuscular injection of 500 μ g cyanocobalamin for 1 month. The oral condition of each case was reassessed at the 1-month follow-up.



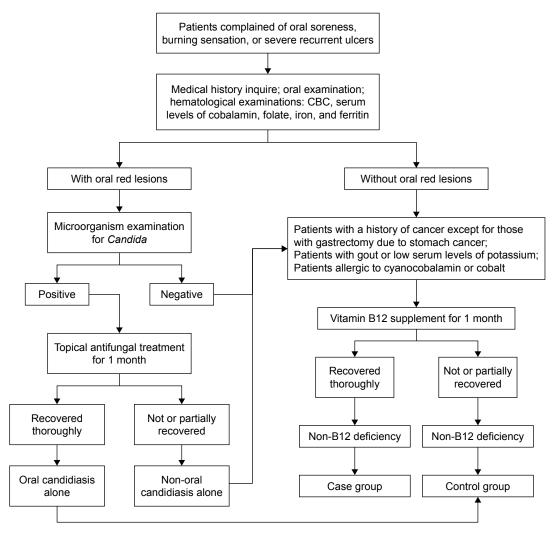

Figure I Flow diagram of the study.

The normalization of both clinical signs and symptoms by cobalamin administration was regarded as the gold standard diagnostic criteria for B12 deficiency. Participants were advised to stop cobalamin supplements and consult their doctors immediately in case of side effects such as diarrhea or allergic symptoms such as hives or rash on any part of the body, swelling of the face, mouth or throat, shortness of breath, or wheezing.

Differential diagnosis of oral "beefy red" patch

The oral "beefy red" patch was evaluated and identified by two clinicians who were trained by the principal investigator (HH). The "beefy red" patch in B12 deficiency is often confused with other oral red lesions (Figure 2). Table 1 shows the differential diagnoses and the characteristic features of each condition. ^{16,19,20,23,24}

Statistical analysis

The sample size yielding a sensitivity of 80% and specificity of 80% was estimated, with a relative error (Δ) of 5%–10%. Based on the formula (N = U α^2 P (1 – P)/ Δ^2), 62–246 patients would be required for the case or control group, with an alpha value of 0.05. Parametric statistical tests were used to analyze the data. The independent samples *t*-test and the chi-squared test were used to analyze the differences between groups with regard to age and gender, respectively. Sensitivity, specificity, and consistency were used to describe the diagnostic value of the clinical and laboratory parameters. SPSS 17.0 (SPSS Inc., Chicago, IL, USA) was used for statistical analysis. $P \leq 0.05$ was considered statistically significant.

Results

A total of 143 patients were initially enrolled; however, 7 patients withdrew from the study due to personal reasons,

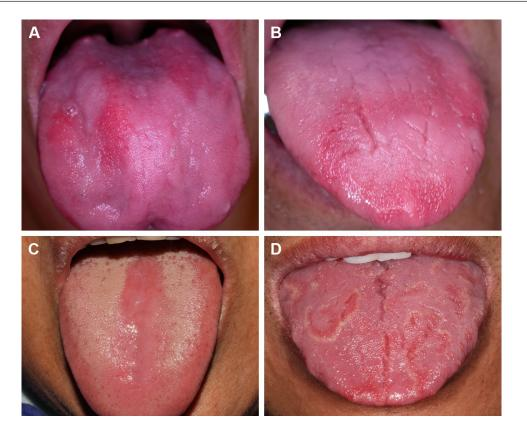

Figure 2 Different oral manifestations of B12 deficiency and other conditions.

Notes: (A and B) Linear or band-like "beefy red" patches on the lingual dorsum in B12 deficiency, (C) confluent erythema on the lingual dorsum and a depapillated area in erythematous candidiasis, (D) circinate, irregular erythema on the dorsum of the tongue surrounded by a slightly elevated keratotic band in geographic tongue.

and thus 136 patients were included in the final analysis. Of these 136 patients, 6 patients were diagnosed with oral candidiasis alone and were classified into the control group. The remaining 130 patients received cobalamin supplementation, as daily cobalamin supplement is recommended to those over 50 years of age and no tolerable upper intake levels of cobalamin is set by the US Institute of Medicine.²² None of the patients experienced any adverse effects due to the cobalamin supplementation. Among the 130 patients,

Table I Oral manifestations of BI2 deficiency and conditions with similar features

Disease	Oral manifestations			
B12 deficiency	Diffuse and bright erythema ("beefy red" patch)			
	with linear, band-like, or irregular shape on any			
	part of the oral mucosa. On the dorsum of the			
	tongue, it presents as an inflamed area initially and			
	gradually progresses to atrophic mucosa. 16,19,20			
Erythematous	Diffuse and confluent erythema mainly on the			
candidiasis	lingual dorsum, presenting as a red depapillated			
	area or on the denture-bearing mucosa. ²³			
Geographic	Circinate, irregular erythema mainly on the			
tongue	anterior two-thirds of the dorsal and lateral			
	surfaces of the tongue; the lesion is surrounded			
	by a slightly elevated keratotic band or line.24			

70 responded well to cobalamin supplement and were therefore identified as having B12 deficiency and classified into the case group. The other 60 patients did not respond to cobalamin supplementation and were assigned to the control group. Thus, there were a total of 66 patients in the control group. Burning mouth syndrome (50/66) was the major diagnosis in the control group, followed by oral candidiasis alone (6/66), recurrent aphthous stomatitis (4/66), and geographic tongue (4/66). Other 2 patients were unidentified, in which the "beefy red" patches continued in spite of cobalamin replacement (Table 2).

Mean patient age was 61.7 years (range, 34–84 years) in the case group vs 58.7 years (range, 38–82 years) in the control group (P = 0.06). The proportion of female patients

Table 2 Oral diseases in the control group patients

Oral diseases	Number
Burning mouth syndrome	50
Oral candidiasis alone	6
Recurrent aphthous stomatitis	4
Geographic tongue	4
Unidentified	2
Total	66

or personal use only.

Table 3 Demographic data of the subjects

	Patient	Control	P-value	
	$group \ (n=70)$	group (n = 65)		
Age (years)* (mean \pm SD)	61.7 ± 12.6	58.7 ± 10.6	0.06*	
Gender#				
Male	30 (42.9%)	25 (37.9%)	0.55#	
Female	40 (57.1%)	41 (62.1%)		

Notes: *The independent samples *t*-test was used for the analysis of quantitative data; *the chi-square test was used for the analysis of enumeration data.

was higher than that of male patients in both groups. Gender distribution was comparable between the two groups (P = 0.55; Table 3).

The presence of multiple "beefy red" patches (beefy) was the main clinical feature in the case group and was observed in 61 of 70 patients; only 2 such cases (the unidentified cases) were noted in the control group. Thus, the sensitivity (Se-beefy) and specificity (Sp-beefy) of this feature for identification of B12 deficiency were 87.1% and 97.0%, respectively, and the Youden index (r) was 0.84. Table 4 shows the diagnostic accuracy of the other clinical parameters currently used for diagnosis of B12 deficiency; these include mean corpuscular volume (MCV) >100 fL, serum cobalamin <200 pg/mL (B200), and serum cobalamin <350 pg/mL (B350). MCV >100 fL was noted in 30 patients in the case group vs 0 patients in the control group; thus, the Se-MCV was only 40% and the r-MCV was 0.4; the Sp-MCV was 100%. Serum cobalamin <200 pg/mL (B200) was observed in 59 patients in the case group; the other 11 patients in the case group had serum cobalamin >200 pg/mL (range, 204–375 pg/mL). In comparison, only 4 patients in the control group had serum cobalamin <200 pg/mL (range, 191–197 pg/mL). Thus, the Se-B200 and Sp-B200 values were 84.3% and 93.9%, respectively, and the r-B200 was 0.78. We also examined how the diagnostic value of B12 was affected when serum cobalamin <350 pg/mL was taken as the diagnostic cutoff, as has been recommended by some researchers.²⁵ A total of 67 patients in the case group had cobalamin

levels <350 pg/mL; the other 3 patients in the case group had cobalamin levels >350 pg/mL (range, 360–374 pg/mL). In comparison, 16 patients in the control group had cobalamin levels <350 pg/mL (range, 191–347 pg/mL). Thus, the sensitivity, specificity, and Youden index changed to 95.7%, 75.8%, and 0.72, respectively. In combination with the "beefy red" patch, the sensitivities of the serum cobalamin values decreased. The Se-B200 decreased from 84.3% to 75.7%, and the Se-B350 decreased from 95.7% to 84.3%. However, the specificities improved markedly: Sp-B200 increased from 93.9% to 98.5%, and Sp-B350 increased from 75.8% to 97.0%. A parallel increase in r-B350 was also noted, from 0.72 to 0.81; however, r-B200 remained essentially unchanged (0.78 vs 0.74; Table 4). These results suggest that the presence of an oral "beefy red" patch has greater accuracy than MCV and other serological parameters for diagnosis of B12 deficiency. Furthermore, the combination of "beefy red" patch and serum cobalamin <350 pg/mL had greater diagnostic accuracy than the combination of "beefy red" patch with serum cobalamin <200 pg/mL; however, the accuracy was slightly lower than that of "beefy red" patch alone (Table 4).

With regard to the diagnostic reliability, "beefy red" patch demonstrated the highest consistency of 91.9% (95% CI, 87.3%–96.5%); this was followed by the combination of "beefy red" patch with cobalamin <350 pg/mL (90.4% [95% CI, 85.5%–95.4%]) and serum cobalamin <200 pg/mL alone (89.0% [95% CI: 83.8%–94.3%]). The MCV value was relatively unreliable, with a low consistency of 70.6% (95% CI: 62.9%–78.3%; Table 4).

Discussion

Cobalamin is mainly derived from animal protein and is released via the action of pepsin and hydrochloric acid in the stomach. In the duodenum, free cobalamin binds to intrinsic factor secreted by gastric parietal cells and is finally absorbed by mucosal cells in the terminal ileum. ^{10,26} Problems anywhere in

Table 4 Values of various clinical and serum indices for diagnosis of B12 deficiency

	Vitamin B12 deficiency		Validity			Reliability	
	Positive (n = 70)	Negative (n = 66)	Sensitivity	Specificity	r	Kappa value	Consistency (95% CI)
"Beefy red" lesions	61	2	87.1%	97.0%	0.84	0.86	91.9% (87.3%–96.5%)
MCV > 100 fL	30	0	40.0%	100%	0.40	0.42	70.6% (62.9%–78.3%)
Cobalamin <200 pg/mL	59	4	84.3%	93.9%	0.78	0.78	89.0% (83.8%–94.3%)
Cobalamin <350 pg/mL	67	16	95.7%	75.8%	0.72	0.72	86.0% (80.2%-91.8%)
B200 – "beefy red"	53	1	75.7%	98.5%	0.74	0.74	86.8% (81.1%-92.5%)
B350 – "beefy red"	59	2	84.3%	97.0%	18.0	0.81	90.4% (85.5%–95.4%)

Notes: r, Youden index; B200 - "beefy red": combination of cobalamin <200 pg/mL with "beefy red" lesions; B350 - "beefy red": combination of cobalamin <350 pg/mL with "beefy red" lesions.

Abbreviation: MCV, mean corpuscular volume.

the metabolic pathway could increase the risk of B12 deficiency. Inadequate dietary intake; ileal malabsorption of cobalamin; decreased secretion of intrinsic factor; and prolonged exposure to drugs such as histamine-2 blockers, metformin, and proton pump inhibitors all increase the risk of B12 deficiency.²⁷

Cobalamin is essential for DNA synthesis. The lack of cobalamin prevents red blood cell division in the marrow and leads to increase in cell size, 17,28,29 resulting in elevation of the hematological parameter of MCV. Hence, MCV > 100 fL (macrocytosis) is often used as a measure for B12 deficiency and even megaloblastic anemia. However, in previous surveys, normal MCV values have been demonstrated in 48%-70% of patients with B12 deficiency^{30,31} and even 17%–21% patients with megaloblastic anemia. 32,33 Consistent with these previous results, only 42.9% of the B12-deficient patients in the present study exhibited macrocytosis; the sensitivity of MCV for B12 deficiency was as low as 40%. Thus, absence of macrocytosis does not necessarily indicate a normal serum cobalamin level. In the present study, the presence of the oral "beefy red" patch was more accurate and reliable for diagnosis of B12 deficiency, with sensitivity of 87.1%, specificity of 97.0%, and consistency of 91.9% (95% CI: 87.3%–96.5%). The usefulness of these oral lesions for diagnosis of cobalamin deficiency may be attributable to the rapid division of oral mucosal epithelial cells. Rapid regeneration of cells means that B12 deficiency-induced disorders of DNA synthesis are likely to manifest earlier than in other tissues. Changes in cell structure and the epithelial keratinization pattern¹⁶ lead to formation of atrophic stratified squamous epithelium, which appears as erythematous macules on clinical examination.20 The evidence from this study suggest that the oral "beefy red" patch is a better clinical marker of B12 deficiency than the MCV value. However, there is so far no evidence to suggest that the size of the oral "beefy red" patch is correlated to the severity of B12 deficiency. Quantitative estimation of the oral "beefy red" lesion and examination of its relationship with disease severity may be an important direction for future research.

In this study, a serum cobalamin level of 200 pg/mL was initially defined as the cutoff point for diagnosis of B12 deficiency; this value is still used in many clinical laboratories. However, its accuracy remains controversial due to the high rate of false-negative results. Based on the benefits of cobalamin supplementation among patients with cobalamin levels between 200 and 350 pg/mL, some researchers have recommended the use of 350 pg/mL as the cutoff value. When we used this cutoff instead of 200 pg/mL, we observed an increase in sensitivity (from 84.3% to 95.7%); however,

the specificity decreased (from 93.9% to 75.8%). This indicates that ~25% of the patients will be misdiagnosed as B12 deficient if the cutoff point of cobalamin was <350 pg/mL. The use of automated analysis of cobalamin levels may have been responsible for the false-positive results. In the serological assay, cobalamin is designed to bind competitively with a reagent intrinsic factor, prior to which anti-intrinsic factor antibodies are removed from the blood sample.^{12,13} However, in the automated assay, it is not possible to exclude interference by the intrinsic factor.^{34,35}

In comparison to serological values, the oral "beefy red" patch appears to be a more feasible clinical marker, with higher validity (Youden index of 0.84) and higher consistency (91.9%; 95% CI: 87.3%–96.5%).

However, the oral "beefy red" patch is often confused with other red lesions on the oral mucosa such as geographic tongue and erythematous candidiasis. To avoid the subjective error resulting from clinical differentiation, the oral mucosal changes were combined with serological parameters such as cobalamin <200 pg/mL and cobalamin <350 pg/mL in the present assessment. The combination of oral "beefy red" patch with cobalamin <350 pg/mL was found to be more valid and reliable than the combination of "beefy red" patch with cobalamin <200 pg/mL. In fact, the combination of "beefy red" patch with cobalamin <350 pg/mL had similar diagnostic accuracy as "beefy red" patch alone.

This study has some limitations. Patients with subclinical B12 deficiency may be asymptomatic. However, all participants in the present investigation were symptomatic; we included only patients who complained of oral soreness, burning sensation, or recurrent ulcers (common presentations of B12 deficiency). This might have resulted in overestimation of the value of the "beefy red" patch in the diagnosis of B12 deficiency.

Conclusion

In conclusion, our results suggest that the oral "beefy red" patch could be useful for diagnosis of B12 deficiency, particularly when used in combination with a cutoff serum cobalamin level of <350 pg/mL. Thus, physicians should pay special attention to oral manifestations during medical history taking and physical examination in high-risk populations such as the elderly, vegetarians, and patients with digestive problems or prolonged exposure to drugs that could cause B12 malabsorption.

Disclosure

The authors report no conflicts of interest in this work.

submit your manuscript | www.dovepress.com

References

- 1. Gröber U, Kisters K, Schmidt J. Neuroenhancement with vitamin B12-underestimated neurological significance. Nutrients. 2013;5(12):
- 2. Andrès E, Loukili NH, Noel E, et al. Vitamin B12 (cobalamin) deficiency in elderly patients. CMAJ. 2004;171(3):251-259.
- Allen LH. How common is vitamin B-12 deficiency? Am J Clin Nutr. 2009;89(2):693S-696S.
- 4. Herrmann W, Obeid R, Schorr H, Geisel J. The usefulness of holotranscobalamin in predicting vitamin B12 status in different clinical settings. Curr Drug Metab. 2005;6(1):47-53.
- 5. Oliveira Martinho K, Luiz Araújo Tinôco A, Queiroz Ribeiro A. Prevalence and factors associated with vitamin B12 deficiency in elderly from Viçosa/MG, Brasil. Nutr Hosp. 2015;32(5):2162-2168.
- 6. van Asselt DZ, Blom HJ, Zuiderent R, et al. Clinical significance of low cobalamin levels in older hospital patients. Neth J Med. 2000; 57(2):41-49.
- 7. Mézière A, Audureau E, Vairelles S, et al. B12 deficiency increases with age in hospitalized patients: a study on 14,904 samples. J Gerontol A Biol Sci Med Sci. 2014;69(12):1576-1585.
- 8. Sethi NK, Robilotti E, Sadan Y. Neurological manifestations of Vitamin B12 deficiency. Internet J Nutr Wellness. 2005;2:1-12.
- 9. Seshadri S, Beiser A, Selhub J, et al. Plasma homocysteine as a risk factor for dementia and Alzheimer's disease. N Engl J Med. 2002; 346(7):476-483.
- 10. Andrès E, Vogel T, Federici L, Zimmer J, Kaltenbach G. Update on oral cyanocobalamin (vitamin B12) treatment in elderly patients. Drugs Aging. 2008;25(11):927-932.
- 11. Clarke R, Refsum H, Birks J, et al. Screening for vitamin B-12 and folate deficiency in older persons. Am J Clin Nutr. 2003;77(5):1241-1247.
- 12. Carmel R, Agrawal YP. Failures of cobalamin assays in pernicious anemia. N Engl J Med. 2012;367(4):385-386.
- 13. Yang DT, Cook RJ. Spurious elevations of vitamin B12 with pernicious anemia. N Engl J Med. 2012;366(18):1742–1743.
- 14. Health Quality Ontario. Vitamin B12 and cognitive function: an evidence-based analysis. Ont Health Technol Assess Ser. 2013;13(23):1-45. eCollection 2013.
- 15. Ganji V, Kafai MR; Third National Health and Nutrition Examination Survey. Demographic, health, lifestyle, and blood vitamin determinants of serum total homocysteine concentrations in the third National Health and Nutrition Examination Survey, 1988–1994. Am J Clin Nutr. 2003:77(4):826-833
- 16. Pontes HA, Neto NC, Ferreira KB, et al. Oral manifestations of vitamin B12 deficiency: a case report. J Can Dent Assoc. 2009;75(7): 533-537.
- 17. Derossi SS, Raghavendra S. Anemia. Oral Surg Oral Med Oral Pathol Oral Radiol Endod. 2003;95(2):131-141.

- 18. Pétavy-Catala C, Fontès V, Gironet N, Hüttenberger B, Lorette G, Vaillant L. [Clinical manifestations of the mouth revealing Vitamin B12 deficiency before the onset of anemia]. Ann Dermatol Venereol. 2003;130(2 Pt 1):191-194. French [with English abstract].
- 19. Graells J, Ojeda RM, Muniesa C, Gonzalez J, Saavedra J. Glossitis with linear lesions: an early sign of vitamin B12 deficiency. J Am Acad Dermatol. 2009;60(3):498-500.
- 20. Flores IL, Santos-Silva AR, Coletta RD, Vargas PA, Lopes MA. Widespread red oral lesions. J Am Dent Assoc. 2013;144(11):1257-1260.
- Chanarin I. Historical review: a history of pernicious anaemia. Br J Haematol. 2000;111(2):407-415.
- 22. Institute of Medicine. Dietary Reference Intakes for Thiamin, Riboflavin, Niacin, Vitamin B6, Folate, Vitamin B12, Pantothenic Acid, Biotin, and Choline. Washington, DC: The National Academies Press; 1998: 340-342.
- 23. Samaranayake L. Essential Microbiology for Dentistry. Edinburgh: Churchill Livingstone/Elsevier Medicine; 2012:308-309.
- Goswami M, Verma A, Verma M. Benign migratory glossitis with fissured tongue. J Indian Soc Pedod Prev Dent. 2012;30(2):173-175.
- Carmel R, Green R, Rosenblatt DS, Watkins D. Update on cobalamin, folate, and homocysteine. Hematology Am Soc Hematol Educ Program. 2003:62-81
- 26. Abboud Leon C, Georges P, Zaeeter W. Vitamin B12 deficiency. N Engl J Med. 2013;368(21):2041.
- 27. Langan RC, Zawistoski KJ. Update on vitamin B12 deficiency. Am Fam Physician. 2011;83(12):1425-1430.
- Aslinia F, Mazza JJ, Yale SH. Megaloblastic anemia and other causes of macrocytosis. Clin Med Res. 2006;4(3):236-241.
- Green R, Datta Mitra A. Megaloblastic anemias: nutritional and other causes. Med Clin North Am. 2017;101(2):297-317.
- 30. Lindenbaum J, Rosenberg IH, Wilson PW, Stabler SP, Allen RH. Prevalence of cobalamin deficiency in the Framingham elderly population. Am J Clin Nutr. 1994;60(1):2-11.
- 31. Bhatia P, Kulkarni JD, Pai SA. Vitamin B12 deficiency in India: mean corpuscular volume is an unreliable screening parameter. Natl Med J India. 2012;25(6):336-368.
- 32. Savage DG, Lindenbaum J, Stabler SP, Allen RH. Sensitivity of serum methylmalonic acid and total homocysteine determinations for diagnosing cobalamin and folate deficiencies. Am J Med. 1994;96(3): 239-246.
- 33. Khanduri U, Sharma A. Megaloblastic anaemia: prevalence and causative factors. Natl Med J India. 2007;20(4):172-175.
- Hamilton MS, Blackmore S, Lee A. Possible cause of false normal B-12 assays. BMJ. 2006;333(7569):654-655.
- 35. Vlasveld LT, van't Wout JW, Meeuwissen P, Castel A. High measured cobalamin (vitamin B12) concentration attributable to an analytical problem in testing serum from a patient with pernicious anemia. Clin Chem. 2006;52(1):157-158; discussion 158-159.

Therapeutics and Clinical Risk Management

Publish your work in this journal

Therapeutics and Clinical Risk Management is an international, peerreviewed journal of clinical therapeutics and risk management, focusing on concise rapid reporting of clinical studies in all therapeutic areas, outcomes, safety, and programs for the effective, safe, and sustained use of medicines. This journal is indexed on PubMed Central, CAS,

EMBase, Scopus and the Elsevier Bibliographic databases. The manuscript management system is completely online and includes a very quick and fair peer-review system, which is all easy to use. Visit http://www.dovepress.com/testimonials.php to read real quotes from published authors.

Submit your manuscript here: http://www.dovepress.com/therapeutics-and-clinical-risk-management-journal

